# EFFECT OF ZINC ACETATE ON THE SEALING AND IRRITATING PROPERTIES OF THE ZINC OXIDE—EUGENOL CEMENT.

Gláucia Helena MOREIRA\* Valdir de SOUZA\*\* Roberto HOLLAND\*\* Orlando SALIBA\*\*\*

ABSTRACT: The influence of the zinc acetate on the sealing properties of the zinc oxide-eugenol cement was analized twenty four hours and fifteen days after root canal fillings of human teeth in vitro. The results showed that the zinc acetate increased significantly the marginal infiltration of the dye, twenty four hours after the root filling. The zinc acetate also elicitated a more intense inflammatory reaction of the rat connective tissue, 7 days after the implantation.

KEY-WORDS: Marginal infiltration; zinc oxide-eugenol; zinc acetate; connective tissue reaction.

The success of the endodontic treatment is directly related with the apical sealing quality of the root filling (DOW and INGLE, 1955). Good sealing property of the zinc oxide-eugenol has been reported (TAKAYAMA et al. 1968). Nevertheless, some others have considered it as a bad sealer (GRIEVE, 1972).

MOLNAR and SKINNER (1942) recommend the use of the zinc acetate to accelerate the setting-time of the zinc oxide-eugenol. According to some reports the zinc acetate can alter the sealing quality of this material (WEINE, 1972; OGAWA et al. 1974; HOLLAND et al. 1976).

However, besides the sealing quality, the success of the root canal treatment has some relation with the biological properties of the filling material. A lot of researchs studied the tissue reactions to zinc oxideeugenol cement (ERAUSQUIM and MURUZABAL, 1967; HOLLAND and LEONARDO, 1968) but there is a lack in the study of the effect of this material with zinc acetate on the connective tissue reaction.

The subject of this paper was to study the effect of zinc acetate on the sealing quality and on the connective tissue reactions to zinc oxide-eugenol.

### MATERIAL AND METHOD

Sixty human teeth recently extracted and stored in water were employed to study the sealing quality of zinc oxide-eugenol. The teeth were dryed and the root external walls were covered with nail polish to hinder lateral infiltration of the dye.

The root canals were instrumented until up the Kerr file n.° 60, thoroughly irrigated

<sup>\*</sup> Bolsista da FAPESP.

<sup>\*\*</sup> Disciplina de Endodontia. Faculdade de Odontologia de Araçatuba, UNESP, São Paulo, Brasil.

<sup>\*\*\*</sup> Disciplina de Odontologia Social. Faculdade de Odontologia de Araçatuba, UNESP, São Paulo, Brasil.

with distilled water and dryed. They were then filled by the single cone technique using gutta-percha points and zinc oxide-eugenol cement with or without zinc acetate in the following proportion: zinc oxide, 300 mg; zinc acetate, 15 mg e eugenol, 0,1 ml.

After root filling, the teeth were stored in moist chambor, at 37.°C, during twenty four hours or fifteen days. After this time the roots were immersed in 2.0% metilene blue dye solution. Twelve hours later the teeth were dryed and breaked along their long axis. The marginal infiltration was measured with a micrometric ocular and the obtained data submitted to a statistical analysis.

In order to analyse the influence of zinc acetate on the connective tissue reaction to the zinc oxide-eugenol, 30 rats were employed. Dentin tubes, 5-7 millimeters in length, made from human dental roots were autoclaved and filled with zinc oxide-eugenol with or without zinc acetate. The tubes were then implanted in the rat subcutaneous connective tissue. The animals were sacrified, 7, 15 and 30 days after the treatment and the pieces removed for histological analysis. After fixation in 10 percent neutral buffered formalim the specimens were decalcified in formic acid-sodium citrate and embedded in paraffin wax. Serial sections 6 micrometers thick were stained with hematoxylin and eosin.

## RESULTS Marginal infiltration

The marginal infiltration average was 30.15 for zinc oxide-eugenol and 45.53 for zinc oxide-eugenol-zinc acetate, after 24 hours, but after longer period (15 days), the averages were 47.27 and 43.80, respectively. The statistical analysis showed significance at 5% level for the difference observed after 24 hours, but the one observed after 15 days was not significant, at the same level.

Rat connective tissue reaction.

Seven days after the implantation of the cement without eugenol there was an intense neutrophilic infiltration, reaching 150 micrometers in depth and showing a lot of cells in degeneration. Next to this inflammatory reaction there was a fibrous capsule, with an average thickness of 450 micrometers, infiltrated by chronic inflammatory cells and exhibiting fibroblast proliferation (figs. 1 and 2). The zinc oxide-eugenol with zinc acetate elicited an inflammatory reaction more intense and extense. The fibrous capsule involving the area of intense inflammatory reaction was thicker than the one observed in the other experimental group (figs. 3 and 4).

Fifteen days after the implatation, no differences were observed between the groups. The inflammatory reaction was less intense and extense and some fibroblastic proliferation nearest the implanted material was observed. The fibrous capsule around the dentin tube had an average thickness of 450 micrometers and presented a mild to moderate chronic inflammatory reaction (figs. 5 and 6).

In the final period of observation the results were also similar with the two studied materials. In direct contact with the implanted materials there was a thin layer of neutrophils in degeneration or connective tissue infil trated by chronic inflammatory cells and some neutrophils. The fibrous capsule was thiner with an average thickness of 150 micrometers. The capsules were well irrigated and had an intense cellular population infiltrated by moderate to intense number of chronic inflammatory cells (figs. 7 and 8).

# DISCUSSION Marginal infiltration

Twenty four hours after root canal filling, the sealing quality of the paste without zinc acetate was better, being the difference of results statistically significant. However the marginal infiltration was higher in the period of fifteen days. These facts suggest the occurence of dimensional alterations in

the filling material, probably a contraction. These data are in agreement with several other experimental works where a higher marginal infiltration is observed as the time goes by (SWARTZ and PHILLIPS, 1962; KAKAR and SUBRANIAN, 1963; CURSON and KIRK, 1968; HOLLAND et al., 1976).

The zinc acetate did not improve the zinc oxide-eugenol sealing qualities. On the contrary, in the 24 hours period it maked worse the sealing qualities. WEINE (1972) repported the zinc acetate does not alter the sealing properties of zinc oxide-eugenol. This data agree with our results in the 15 days postoperative period. But the results in the 24 hours period are in agreement with OGAWA et al. (1974) data and in desagreement with GOING et al. (1960) and HOL-LAND et al. (1976) ones. These desagreements are elucidated by the fact that little amounts of zinc acetate may cause worse the sealing qualities of the cement, while higher amounts improve this qualities (HOLLAND et al. 1976). In the experimental group of zinc oxide-eugenol with zinc acetate the results were the same in both postoperative periods. This occurred probably the zinc acetate not only accelerates the seatting time but also the volumetric alterations.

#### Connective tissue reaction.

The reactions of the connective tissue showed that zinc oxide-eugenol is an irritant material. This data agree with the results of others experimental works (MITCHELL, 1959; RAPPAPORT et al., 1964; McSHANE et al., 1970; HOLLAND et al., 1971). The irritational power of the studied material has direct relation with its components. The few works that studied the tissue reaction to the zinc oxide showed it is not so irritant (DIXON and RICKERT, 1933; TAGLIAVINI, 1973). The zinc acetate was considered highly irritant to the connective tissue (TAGLIAVINI, 1973). But the most stu-

died component was the eugenol. Many experimental researchs showed this substance is highly irritant to the connective tissue (COOLIDGE, 1932; TORNECK, 1961; HOLLAND et al., 1969) and that the irritation power of the zinc-oxide-eugenol has a direct relation with the amount of eugenol in the cement (HOLLAND et al., 1971; MILANEZI and HOLLAND, 1973).

MOLNAR (1967) and BEIGELIS and MACCHI (1976) repported that after the setting remains free eugenol in the cement. According to MOLNAR (1967) the amount of free eugenol affects the connective tissue response. BEIGELIS and MACCHI (1976) beleave that accelerating the setting time of the cement, with a chemical accelerator, a higher amount of free eugenol will be obtained. This fact woul elucidate the more severe reaction of the connective tissue to the cement with zinc acetate, 7 days after the treatment. However, the similarity of results in the other experimental period suggests that most part of free eugenol was eliminated by the organism.

The results of the tests on the sealing property and the ones about the connective reaction do not encourage the use of zinc acetate in the zinc oxide-eugenol cement.

#### CONCLUSIONS

Twenty four hours after the cement preparation, the zinc acetate increases, significantly at the level of 5%, the marginal infiltration of the zinc oxide-eugenol to the metilene blue dye. In the period of 15 days no statistical significant differences were observed. The zinc acetate increases the rat connective tissue reaction to the cement, in the period of 7 days after the implantation; in longer postoperative periods (15 and 30 days) the connective response was the same for both cements with or without zinc acetate.

MOREIRA, G.H., SOUZA, V., HOLLAND, R. & SALIBA, O. Efeito do acetato de zinco na qualidade seladora e na reação do tecido conjuntivo do rato ao cimento de óxido de zinco e eugenol.

RESUMO: Com a finalidade de verificar a influência do acréscimo de acetato de zinco ao cimento de óxido de zinco e eugenol, o presente trabalho foi desenvolvido em duas etapas. Na primeira, 60 dentes humanos foram instrumentados e seus canais obturados com cimento de óxido de zinco e eugenol acrescido ou não de acelerador. Após as obturações dos canais, os espécimes foram armazenados em câmara úmida. Decorridos os períodos de 1 e 15 dias, dez espécimes de cada grupo, dentro de cada período, foram mergulhados em solução de azul de metileno a 2% durante 12 horas. Seguiu-se o seccionamento longitudinal das raízes ao nível dos canais radiculares e a mensuração da infiltração do corante, com o auxílio de uma lupa ocular micrometrada. As medidas obtidas foram analisadas estatisticamente. Na segunda etapa, 30 ratos receberam implantes dorsais bilaterais de tubos de dentina preenchidos com cimento de óxido de zinco e eugenol, acrescido ou não de acetato de zinco. Decorridos os períodos experimentais de 7, 15 e 30 dias, os animais foram sacrificados e os espécimes processados para permitir análise histológica. Observou-se que o acrescimo de acetado de zinco ao cimento de óxido de zinco e eugenol, no período inicial (24 horas), produziu um aumento de infiltração marginal, estatisticamente significante ao nível de 5%. No período mais longo (15 dias) não houve diferenças estatísticas nos dois grupos experimentais. Em relação aos implantes, verificou-se que o acréscimo de acetato de zinco ao cimento de óxido de zinco e eugenol, no período inicial (7 dias), evidenciou uma resposta inflamatória mais intensa por parte do tecido conjuntivo subcutâneo do rato. Nos períodos longos (15 e 30 dias), não houve diferenças na resposta tecidual ao cimento de óxido de zinco e eugenol acrescido ou não de acetado de zinco.

#### REFERENCES

- BEIGELIS, A.A. & MACCHI, R.L. 1976. Boletin de extractos Y notas de trabajos científicos de La Faculdad UBA, 1:43.
- COOLIDGE, E.D. 1932. Reaction of dog tissue to drugs used in root canal treatment. J. amer. dent. Assoc., 19: 747-759.
- CURSON, I. & KIRK, E.E. J. 1968. An assesment of root canal sealing cements. *Oral Surg.*, 26: 229-236.
- DIXON, M. & RICKERT, V.G. 1933. Tissue tolerance to foreign materials. J. amer. dent. Assoc., 20: 1458-1472.
- DOW, P.R. & INGLE, J.I. 1955. Isotope determination of root canal failure. *Oral Surg.*, 8:1100-1104.
- ERAUSQUIN, J. & MURUZÁBAL, M. 1967. Root canal fillings with zinc oxide-eugenol cement in the rat molar. *Oral Surg.*, 24:547-558
  - GOING, R.E., MASSLER, M. & DUTE, H.L. 1960. Marginal penetration of dental restorations by different radiactive isotopes. *J. dent. Res.*, 39:273-284.
- GRIEVE, A.R. 1972. Sealing properties of cements used in root filling. *Brit. dent. J.*, 132:19-22.
- HOLLAND, R. & LEONARDO, M.R. 1968. Processo de reparo de dentes com rizogênese

- incompleta após tratamento endodôntico. Contribuição ao estudo. Rev. bras. Odont., 25:370-377.
- HOLLAND, R., NERY, M.J. SOUZA, V., BERNABÉ, P.F.E. & PANNAIN, R. 1976. Propriedade seladora de alguns materiais obturadores temporários. Rev. Ass. paul. cirurg. Dent., 30:75-178.
- HOLLAND, R., SOUZA, V., HOLLAND, C.Jr. & NERY, M.J. 1971. Estudo histológico do comportamento do tecido subcutâneo do rato ao implante de alguns materiais obturadores de canal radicular. Influência da proporção pó-líquido. Rev. Ass. paul. cirurg. Dent., 25: 101-110.
- HOLLAND, R., SOUZA, V. & MILANEZI, L.A. 1969. Behaviour of pulp stump and periapical tissues to some drugs used as root canal dressings. A morphological study. *Rev. bras. Pesq. med. biol.*, 2:13-23.
- McSHANE, C.J., STIMPSON, P.G.S., BUGG, J.L. & JENNINGS, R.E. 1970. Tissue reactions to Dycal. J. Dent. Child., 37: 466-474.
- MILANEZI, L.A. & HOLLAND, R. 1973. Estudo morfológico comparativo entre alguns tipos de cimentos cirúrgicos. Rev. Fac. Odont. Araçatuba, 2: 65-82.

## EFFECT OF ZINC ACETATE ON ZINC OXIDE-EUGENOL

- MITCHELL, D.F. 1959. The irritational qualities of dental materials. J. amer. dent. Assoc., 59: 954-966.
- MOLNAR, E.J. 1967. Residual eugenol from zinc oxide-eugenol compounds. J. dent. Res., 46:645.
- MOLNAR, E.J. & SKINNER, E.W. 1942. A study of zinc oxide-resin cements. I Some variables which affect the hardening time. J. amer. dent. Assoc., 29:744-751.
- OGAWA, A.T., HOLLAND, R. & SOUZA, V. 1974, Influência do selamento cavitário no processo de reparo da polpa dental após pulpotomia e proteção com hidróxido de cálcio. Rev. Fac. Odont. Araçatuba, 3:51-59.
- RAPPAPORT, H.M., HADDONFIELD, N.J., LILLY, G.E. & KAPSIMALIS, P. 1964. Toxicity of endodontic filling materials. Oral Surg., 18:785-802.
- SWARTS, M.L. & PHILLIPS, R.W. 1962. Influence of manipulative variable on the mar-

- ginal adaptation of certain restorative materials. J. prosth. Dent., 12:172-181.
- TAGLIAVINI, R.L. 1973. Reação do tecido conjuntivo do rato ao implante de alguns componentes de fórmulas de cimentos cirúrgicos. Tese de Doutor., Fac. Odont. Araçatuba
- TAKAYAMA, S., RUSSO, M. & HOLLAND, R. 1968. Permeabilidade e infiltração marginal de radioisótopo em restaurações dentais. Estudo realizado com materiais temporários e pastas obturadoras de canais radiculares. Rev. bras. Odont., 25:60-67.
- TORNECK, C.D. 1961. Reaction of hamster tissue to drugs used in sterilization of the root canal. Oral Surg., 14:730-747.
- WEINE, F.S. 1972. Endodontic therapy. The C.V. Mosby Company, 3. a ed., Saint Louis.

Recebido para publicação em 11/9/81.

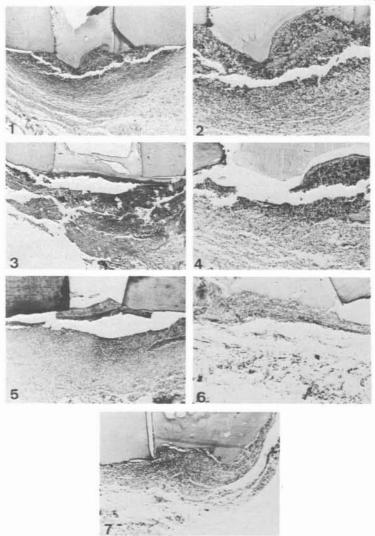

Fig. 1 — Zinc oxide-eugenol without zinc acetate, 7 days after the implantation. The material is surrounded by severe acute inflammatory reaction. H.E.X40.

- Fig. 2 Higher magnification of figura 1 showing details of the inflammatory reaction. H.E. X100.
- Fig. 3 Zinc oxide-eugenol with zinc acetate, 7 days after the implantation. The severe acute inflammatory reaction is more extensive than the one observed in figure 1. H.E. X40.
- Fig. 4 Zinc oxide-eugenol without zinc acetate, 15 days after the implantation. There are numerous neutrophiles in contact with the implanted material. The extension of the inflammatory reaction is minor than the one observed in the 7 days postoperative period. The area infiltrated by neutrophiles is surrounded by a fibrous capsule with chronic inflammatory cells. H.E. X100.
- Fig. 5 Zinc oxide-eugenol with zinc acetate, 15 days after the implantation. There is a thin area of neutrophilic infiltration between the material and the fibrous capsule. H.E. X40.
- Fig. 6 Zinc oxide-eugenol without zinc acetate, 30 days after the implantation. A fibrous capsule with moderate chronic inflammatory reaction contacts the material. H.E. X100.
- Fig. 7 Zinc oxide-eugenol with zinc acetate, 30 days after the implantation. There is a moderate chronic inflammatory reaction in the fibrous capsule near the implanted material. H.A. X100.